



## The first isolation and molecular characterization of camelpox virus in Ethiopia



Gelagay Ayelet<sup>a,d,\*</sup>, Shiferaw Jenberie<sup>a</sup>, Alebachew Belay<sup>a</sup>, Awol Mohammed<sup>b</sup>, Bereket Mola<sup>b</sup>, Yonas Gizaw<sup>b</sup>, Yibeltal Muhie<sup>b</sup>, Esayas Gelaye<sup>a</sup>, Kassahun Asmare<sup>c,d</sup>, Eystein Skjerve<sup>d</sup>

<sup>a</sup> National Veterinary Institute, P.O. Box 19, Debre-Zeit, Ethiopia

<sup>b</sup> Jigjiga University College of Veterinary Medicine, Jigjiga, Ethiopia

<sup>c</sup> School of Veterinary Medicine Hawassa University, P.O. Box 5, Hawassa, Ethiopia

<sup>d</sup> Centre for Epidemiology and Biostatistics, Norwegian School of Veterinary Science, P.O. Box 8146, 0033 Oslo, Norway

### ARTICLE INFO

#### Article history:

Received 12 February 2013

Revised 26 March 2013

Accepted 1 April 2013

Available online 8 April 2013

#### Keywords:

Camelpox  
Epidemiology  
Virus isolation  
Sequencing  
Ethiopia

### ABSTRACT

A cross-sectional study was conducted from November 2011 to April 2012 in Chifra district of Afar and in Jigjiga Zone of Somali Regional States of Ethiopia with the aims of assessing the epidemiology of camelpox and isolate and molecularly characterize the virus. The study included a questionnaire, active disease search and virus isolation and sequencing. A total of 24 (4.50%) and 12 (3.0%) camels in Afar and Jigjiga respectively were found clinically sick of camelpox during the study period. The questionnaire survey indicated that camelpox is the most common disease in the areas in which 125 (96%) of the respondents reported the frequent occurrence of camelpox in their herds especially during rainy season. The PCR result revealed 12 out of 17 tested samples were positive, of which seven of them collected from Jigjiga zone showed the characteristic PCR positive bands of 881 bp size fragments while five of the Afar samples gave two faint bands. Ethiopian isolates, specially isolated from Somali have very high identity with comparable sequences of CMLV M-96 from Kazakhstan and CMLV CMS from Iran. Out of the total of 780 bp analogous sequences, Ethiopian isolates differ only in two positions, while CMLV-Teheran differed at four nucleotide positions. The successful isolation and molecular characterization of camelpox virus in Ethiopia, which could help for early diagnosis and control of the disease in the country.

© 2013 Elsevier B.V. All rights reserved.

### 1. Introduction

Camelpox is one of the most important infectious and contagious diseases of camels in almost every region where the camel is reared with the exception of Australia. The disease is caused by the camelpox virus (CMLV), which belongs to the Orthopoxvirus (OPV) genus of the Poxviridae family. It is closely related to the Variola virus, the etiological agent for smallpox (Duraffour et al., 2011; Gubser and Smith, 2002; OIE, 2008). Camelpox has a considerable economic importance due to high morbidity, relatively high mortality in younger animals, loss of condition and reduced milk production in lactating ones (Azwai et al., 1996).

Transmission of camelpox occurs by direct contacts with sick animals through skin abrasions or via aerosols (Khalafalla and Mohamed, 1996; Wernery and Kaaden, 2002). Scab materials, saliva and secretions of affected camels may shed virus to the environment, such as water which becomes then the source of infection (Khalafalla, 2007). Various studies have demonstrated

that the incidence of camelpox outbreaks increases during rainy seasons with the appearance of more severe forms of the disease (Khalafalla, 2007; Wernery et al., 1997a). This may be due to the fact that moisture may enhance virus stability in the environment and increase subsequent transmission to susceptible animal. It could also be associated with the involvement of arthropods which are abundant during rainy seasons which may serve as a mechanical vector of the virus. The latter idea is evidenced by the isolation of CMLV from *Hyalomma dromedarii* ticks (Wernery et al., 1997a, 2000; Wernery and Zachariah, 1999).

The clinical manifestations range from unapparent infection to mild, moderate, and less commonly severe systemic infection and death (Abu Elzein et al., 1999). Young calves and pregnant females are more susceptible (Al-Zi'abi et al., 2007; Wernery and Kaaden, 2002). The disease is characterized by fever, enlarged lymph nodes and skin lesions. Skin lesions appear 1–3 days after the onset of fever, starting as erythematous macules, developing into papules and vesicles and later turning into pustules. These lesions first appear on the head, eyelids, nostrils and the margins of the ears. Later, skin lesions may extend to the neck, limbs, genitalia, mammary glands and perineum. In the generalized form, pox lesions may cover the entire body. Skin lesions may take up to

\* Corresponding author at: National Veterinary Institute, P.O. Box 19, Debre-zeit, Ethiopia. Tel.: +251 114338411; fax: +251 114339300.

E-mail address: [gelagayayelet1@gmail.com](mailto:gelagayayelet1@gmail.com) (G. Ayelet).

4–6 weeks to heal. In the systemic form, pox lesions are found associated with the mucous membranes of the mouth, respiratory and digestive tracts (Wernery and Kaaden, 2002). Tentative diagnosis of camelpox can be made based on clinical signs and pox lesions, but will confuse with other viral diseases, such as contagious ecthyma (parapoxvirus) and papillomatosis (papillomavirus), therefore differential diagnosis is needed (Wernery and Kaaden, 2002). Five complementary techniques might be advised for camelpox diagnosis: transmission electron microscopy (TEM), cell culture isolation, standard PCR assays, immunohistochemistry and demonstration of neutralizing antibodies (Balamurugan et al., 2009; Duraffour et al., 2011; OIE, 2008; Wernery et al., 1997a).

Camelpox can be controlled or prevented by vaccination. Currently there are two types of vaccines, live attenuated and inactivated camelpox vaccines. A live attenuated vaccine gives long-term protection against camelpox. However, a booster vaccination is recommended for young animals vaccinated before the age of 6–9 months. When inactivated vaccine is used, the animals must be vaccinated annually (OIE, 2008; Wernery, 2000; Wernery and Zachariah, 1999).

Camelpox outbreaks have been reported in the Middle East (Bahrain, Iran, Iraq, Oman, Saudi Arabia, United Arab Emirates and Yemen), in Asia (Afghanistan and Pakistan), in Africa (Algeria, Egypt, Ethiopia, Kenya, Mauritania, Morocco, Niger, Somalia and Sudan) and in the southern parts of Russia and India (OIE, 2008; Wernery and Kaaden, 2002; Wernery et al., 1997b). Even though the occurrence of camelpox in Ethiopia is frequently reported by field veterinarians and camel herders; the epidemiology of the disease is not well studied. The only study in Ethiopia was reported from the Borena area (Megerssa, 2010). His study was mainly based on observation of cases and the study reported the occurrence of seasonal variations; 14.2%, 0.3% and 0% prevalence during minor wet, major wet and dry seasons respectively.

Despite the fact that Camelpox has been recognized clinically and known for its economic importance, to our knowledge no successful attempts have been made to isolate the virus in Ethiopia. Therefore, this study was designed to isolate and conduct molecular characterization on locally circulating Camelpox virus in Ethiopia.

## 2. Materials and methods

### 2.1. Study area

The study was conducted from November 2011 to April 2012 in Chifra district of Afar and in four districts (Jigjiga, Fafaan, Hordha and Golajoo) Jigjiga Zone of Somali regional states of Ethiopia. The two regions are known for their large camel population in the country. The population of Afar and Somali Regional States are predominantly pastoralist whose livelihoods largely depend on livestock in the semi-arid and arid environment.

Chifra district of Afar lies in the Northern parts of the Rift Valley at about 450 km East of Addis Ababa. The topography of the area varies from hilly escarpment on the western and southern edges with an altitude of 1,000–1,500 m above sea level. The Jigjiga Zone is located in Somali regional state in Eastern part of Ethiopia about 630 km from Addis Ababa. The altitude of the zone ranges from 500 to 1650 m above sea level. The climate of Jigjiga is semi-arid type which is characterized by high temperature (MOARD-PADS, 2004).

### 2.2. Study design, study population and sampling strategy

The study populations were one humped camels herd. The sampling procedure followed was purposive sampling because strictly

random sampling procedure might not be possible due to mobile, scattered and less accessible nature of pastoral communities. The starting point for sampling was that 10% of the animals would be sick from camel pox (Megerssa, 2010) and we hypothesized that 80% of sick animals would give us an isolate. Further, we wanted to compare between Afar and Somali areas, assuming 10% in one and a lower level at 5% in the other. This would lead to a sample size of 474 from each area (Sergeant, 2012). At the field a total 553 camels from Afar and 400 camels from Jigjiga were examined during study period. Selection of villages from the study districts were performed based on their proximity to the towns and access of transportation service. The household heads were selected based on camel possessions and all camels within the herd were clinically observed for the presence of any camelpox lesion.

### 2.3. Study methods

#### 2.3.1. Questionnaire survey

Totally 130 respondents (eighty in Chifra and fifty in Jigjiga) were purposively selected and interviewed using a semi-structured questionnaire to assess the presence of camelpox in their herds. Data on age, sex, herd size, animal management, productivity, seasonality and other hypothesized risk factors were recorded.

#### 2.3.2. Sample collection

Tissue samples of skin biopsies were collected from the total of 24 (twelve from each area) camels showing suspected camelpox lesions during the study period. About 2–3 g of tissue samples were collected and placed in a bottle with a 50% phosphate buffer saline (PBS) at a pH of 7.2–7.6 with antibiotics (gentamycin). Species, identification number, sex, age and village were labeled, and samples were immediately placed in a cold box and transported to National Veterinary Institute (NVI), Debre Zeit. Once the samples arrived at NVI, they were placed at  $-20^{\circ}\text{C}$  until processed.

#### 2.3.3. Virus isolation

The biopsy samples were thawed at room temperature and washed three times using sterile PBS at a pH of 7.2 under laminar air flow hood. About 1 g of the samples was grounded using sterile mortar and pestle by adding 10 ml of sterile phosphate buffer saline (PBS) containing gentamycin. The tissue suspension was centrifuged at 1,500 rpm for 15 min. The supernatant was collected and about 1 ml was inoculated on Vero monolayer cells grown on 25 cm<sup>2</sup> tissue culture flasks and then flashed with growth media and incubated at 37 °C and 5% CO<sub>2</sub> in a humidified incubator. Cells were monitored for cytopathic effect (CPE) daily, and frozen when CPE was exhibited.

#### 2.3.4. Polymerase chain reaction and sequencing

The confirmatory diagnosis of the cell culture positive samples were made by conventional PCR using primers that amplify the Acidophilic-type inclusion protein (ATIP) gene, which could enable to differentiate camelpox virus from other orthopoxviruses (Meyer et al., 1997). DNA was extracted by using the DNeasy Tissue Kit (Qiagen, Germany) according to the manufacturer's instructions. DNA amplification was carried out in a final volume of 50 µl containing: 5 µl of 10 × PCR buffer, 1.5 µl of MgCl<sub>2</sub> (50 mM), 1 µl of dNTP (10 mM), 1 µl of forward primer, 1 µl of reverse primer, 5 µl of DNA template, 0.5 µl of Taq DNA polymerase and 35 µl of nuclease-free water. Amplification was performed using primer pair: 5'-AATACAAGGAGGATCT-3' and 5'-CTTAACCTTTTCTTTCTC-3' (OIE, 2008). The reaction conditions were: first denaturation for 5 min at 94 °C followed by second cycle: 1 min at 94 °C, 1 min at 45 °C, 2.5 min at 72 °C for 29 cycles and final extension at 72 °C for 10 min.

The amplified PCR products of nine isolates were further characterized by sequencing. The sequenced result was assembled and nucleotide plot identity was constructed using bio-edit software [www.mbio.ncsu.edu/BioEdit/bioedit.html](http://www.mbio.ncsu.edu/BioEdit/bioedit.html) from partial ATIP gene sequences in comparison with reference strains found in Genbank.

### 3. Result

#### 3.1. Questionnaire survey

In this study, the result of the questionnaire survey indicates that camelpox is the most common disease in the study areas in which 96% (n0125) of the respondents reported the frequent occurrence of camelpox in their herds. Similarly, with regard to seasonal occurrence, 84.6% (n = 110) of the respondents indicated that camelpox is prevalent during rainy season of the year particularly among young camels.

#### 3.2. Field clinical examination

A total of 24 (4.50%) camelpox in Afar and 12 (3.0%) in Jigjiga were found clinically sick of camelpox (Fig. 1). The disease was more prevalent and severe in young ( $\leq 2$  years) animals than adults. During clinical examination camels with typical pox lesions; macules, pustules and scabs involving most of the body with more lesions around the eyes, lips, nares, the thighs and the upper neck region were encountered.

#### 3.3. Virus isolation

Out of the 24 tissue samples processed 17 of them were positive, which have showed cytopathic effects characterized by small syncytia, cell ballooning, rounding, aggregation and detachment (sloughing) of the cell sheet within 7–10 days post inoculation.

#### 3.4. PCR and sequence result

The extracted DNA was Amplified and 12 out of 17 tested samples were positive, of which seven of the samples collected from Somali showed the characteristic PCR positive bands with 881 bp size fragments but five of the Afar samples gave two faint bands (about 881 bp and 486 bp) as seen in Fig. 2. The plot identity for nucleotide sequence at Acidophilic-type inclusion protein (ATIP) gene showed that the full sequence of camelpox viruses isolated



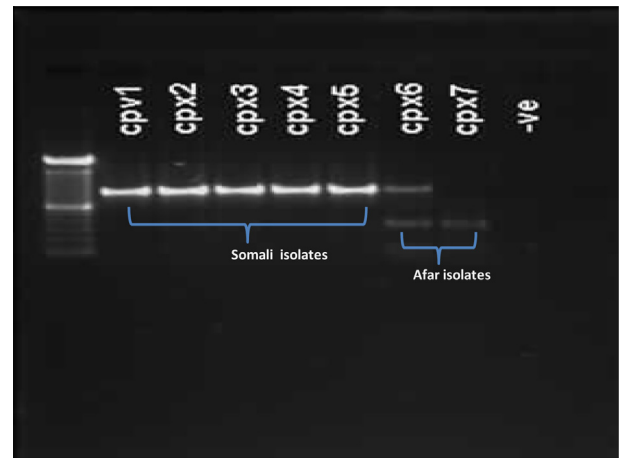

**Fig. 2.** Camelpox PCR positive bands on gel electrophoresis. Camelpox was amplified by primers designed to amplify ATIP gene (Meyer et al., 1994). Lanes 1–5 (camelpox viruses from Jigjiga) gave 881 bp band, Lanes 6 and 7 are camelpox viruses from Afar (gave band with about 500 bp).

from Somali area is recovered, while those isolated from Afar gave short sequence (enabled to sequence with only the reverse primer and the first about 300 nucleotide could not be sequenced). Ethiopian isolates, specially isolated from Somali are highly identical with comparable sequences of CMLV M-96 from Kazakhstan (GenBank ID: AF438165.1) and CMLV CMS from Iran (GenBank ID: AY009089). From the total of 780 bp analogous sequences, Ethiopian isolates differ only in two positions, at position seven nucleotide deletion is obtained for most isolates except one (CPX-12) and at position 342 Thymine is substituted by Cytosine for Ethiopian isolates except CPX-8R virus (Fig. 3). While, CMLV-Teheran (GenBank ID: X69774) differed at four nucleotide positions from Ethiopian isolates, but the nucleotide deletion at position seven is also observed in this virus (Fig. 3) (see Table 1).

### 4. Discussion

Inoculation of clinical material from the suspected camelpox lesions in Vero cells were done successfully and characteristic cytopathic effects (CPE) of Camelpox virus were observed within 7–10 days of incubation. This agrees with the report made by Wernery et al., 1997b where scab samples collected from camels grow well in Vero cells (Khalafalla and Mohamed, 1998). We also observed that the CPE produced by camelpox virus in all cell culture consisted of rounding of cells, plaque formation, cytoplasmic elongation and multinucleated giant cell formation. The confirmatory diagnosis of the suspected camelpox virus was made by conventional PCR performed according to the method described by Meyer et al. (1997), where specific 881 bp amplification products was obtained for camelpox virus isolated from Somali area, but two faint bands were recovered for Afar isolates. These finding is not in agreement with some research reports (Ali et al., 2009; Khalafalla and Mohamed, 1998; Meyer et al., 1997) in using PCR ATIP position 881 bp were identified for all of their isolates. In contrast Yousif and Al-Naeem (2012) reported the recovery of about 1500 bp from camelpox vaccine strain at the same position. The recovery of a shorter sequence (about 486 bp) length by only reverse primer from Afar isolates, might be due to occurrence of gene deletion or change at the point of forward primer attachment site. The discovery of different types of virus in Afar and Somali might be due to presence of long distance between two study areas (about 500 km), unlikely to mix the herd through grazing or trade.



**Fig. 1.** Photo of camelpox lesions. Pox lesions concentrated on nostril and lips.



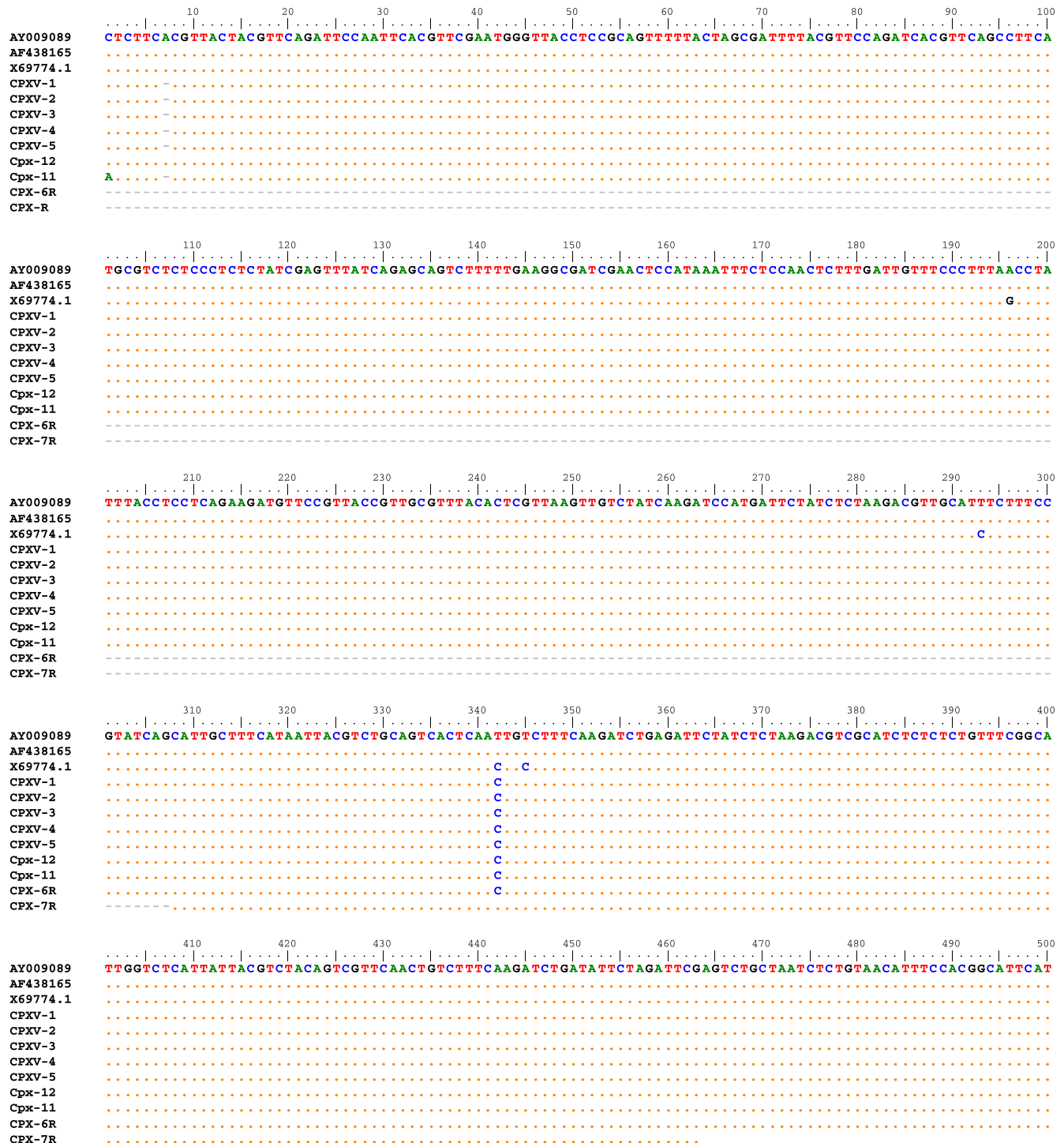

**Fig. 3.** Plot identity for nucleotide sequences of camelpox virus of Ethiopian isolates in comparison with reference strains. Only nucleotide differences are shown. Identical nucleotides are indicated as dot and deleted nucleotides are indicated as dash. At position 7 nucleotide deletion obtained for most Ethiopian isolates, at position 342 thymine is substituted by cytosine for most Ethiopian isolates.

This is the first study that attempted to isolate and molecularly characterize the camelpox virus in the country. Tentative diagnosis of camelpox can be made based on clinical signs and pox lesion, but will confuse with other viral diseases, such as contagious ecthyma and papillomatosis, therefore confirmatory diagnosis is needed (Wernery and Kaaden, 2002). The ability to confirm a clinical diagnosis of camelpox through rapid molecular testing would be of critical importance in efforts to control and eradicate the disease. Since camelpox affects

only camel, its causative agent has no wildlife reservoir and availability of diagnostic tests and vaccines to diagnose the disease and block its transmission; camelpox meets the basic requirements to be a candidate for eradication (Aylward et al., 2000). Just like smallpox in humans, the disease could be eliminated by isolating sick camels and vaccinating the rest, using either the traditional vaccinia virus vaccine or a more recently developed camelpox virus vaccine (Bray and Babiuk, 2011).



**Table 1**

Origin of camelpox viruses used for multiple alignment.

No	Sample code	Place of collection	Accession number	Reference
1	Camelpox virus CMS	Iran	AY009089	Gubser and Smith (2002)
2	Camelpox virus M-96	Kazakhstan	AF438165	Afonso et al. (2002)
3	CMLV-Teheran	Iran	X69774	Meyer and Rziha (1993)
4	CPX-1	Somali, Ethiopia	KC409644	This study
5	CPX-2	Somali, Ethiopia	KC409645	»
6	CPX-3	Somali, Ethiopia	KC409646	»
7	CPX-4	Somali, Ethiopia	KC409647	»
8	CPX-5	Somali, Ethiopia	KC409648	»
9	CPX-11	Somali, Ethiopia	KC409651	»
10	CPX-12	Somali, Ethiopia	KC409652	»
12	CPX-6R	Afar, Ethiopia	KC409649	»
13	CPX-7R	Afar, Ethiopia	KC409650	»

In the current study, out of 953 camels examined, typical clinical signs of camelpox were observed on 36 (3.8%) camels with localized to generalized lesions. All the affected camels during this study were young immature camels below two years old. This is supported by the findings of different researchers (Al-Zi'abi et al., 2007; Megerssa, 2010; Wernery and Kaaden, 2002) who stated that camelpox primarily affects young camels and cause benign to severe generalized pox lesions. According to the present study, camelpox seems to be endemic in the study area with sporadic occurrence and at outbreak scale in wet season. This is in agreement with report of Khalafalla and Mohamed (1998) who observed that camelpox occurs in epizootic forms appearing from time to time depending on the season and availability of susceptible animals. The low number of cases (3.8%) observed in this study might be due to the season of the study period, as the study was conducted during the dry season in which low number of cases were expected to occur. The present report was higher than 0.45% reported by Demeke (2002) in Afar and Eastern Amhara Region in which out of 1100 camels examined only five camels showed typical sign of camel pox and lower than 14.2% which is reported by Megerssa (2010) in Borana lowlands during the minor winter season. The low number of positives in our study did not allow any statistical comparisons, as also the sampling was more by convenience and clustered in camel herds.

The camel herders reported the frequent occurrence of camelpox in their herd with highest prevalence during the rainy season more on young age groups. This is in agreement with a reports of (Al-Zi'abi et al., 2007; Megerssa, 2010; Wernery and Kaaden, 2002) which state a rise in camelpox outbreaks occurs in endemic areas during the rainy season. This might be due to the fact that moisture may enhance virus stability in the environment and increase subsequent transmission to susceptible animal due to the high occurrence of arthropods during the rainy season.

## 5. Conclusion

This study revealed that camelpox is among the most important diseases of camel. The viruses isolated from Somali are highly similar with Kazakhstan and Iran isolates at ATIP gene position. Although camelpox has been known in Ethiopia, to our knowledge

this is the first study that report isolation and molecularly characterized the virus in the country. This rapid confirmatory test of camelpox virus using molecular technique could help to improve the understanding of animal health professional and policy makers on camelpox and for the control and eventual eradication of disease in Ethiopia.

## Acknowledgements

The authors are highly indebted to the National Agricultural Research Fund of the Ethiopian Institute of Agricultural Research for the financial support and the National Veterinary Institute for hosting and providing all the necessary facilities for smooth and effective execution of this work. The cost of sequencing is covered by Norwegian school of Veterinary science.

## References

- Abu Elzein, E.M.E., Gameel, A.A., Ramadan, R.O., Housawi, F.M.T., 1999. An eruptive moderate form of camelpox infection in dromedary camels (*Camelus dromedarius*) in Saudi Arabia. *Revue Scientifique et Technique de l'Office International des Epizooties* 18, 749–752.
- Afonso, C.L., Tulman, E.R., Lu, Z., Zsak, L., Sandybaev, N.T., Kerembekova, U.Z., Zaitsev, V.L., Kutish, G.F., Rock, D.L., 2002. The Genome of Camelpox Virus. *Virology* 295, 1–9.
- Ali, H.M.S., Khalafalla, A.I., Nimir, A.H., 2009. Detection of camel pox and vaccinia viruses by polymerase chain reaction. *Tropical Animal Health and Production* 41, 1637–1641.
- Al-Zi'abi, O., Nishikawa, H., Meyer, H., 2007. The first outbreak of camelpox in Syria. *Journal of Veterinary Medical Science* 69, 541–543.
- Aylward, B., Hennessey, K.A., Zagaria, N., Olive, J.M., Cochi, S., 2000. When is disease eradicable? 100 years of lessons learned. *American Journal of Public Health* 90, 1515–1520.
- Azwai, S.M., Carter, S.D., Woldehiwet, Z., Wernery, U., 1996. Serology of Orthopoxvirus cameli infection in dromedary camels: Analysis by ELISA and western blotting. *Comparative Immunology Microbiology and Infectious Diseases* 19, 65–78.
- Balamurugan, V., Bhanuprakash, V., Hosamani, M., Jayappa, K.D., Venkatesan, G., Chauhan, B., Singh, R.K., 2009. A polymerase chain reaction strategy for the diagnosis of camelpox. *Journal of Veterinary Diagnostic Investigation* 21, 231–237.
- Bray, M., Babiuk, S., 2011. Camelpox: target for eradication? *Antiviral Research* 92, 164–166.
- Demeke, A.M., 2002. Study on Mange, Pox and Dermatophilosis of camels in Afar and Eastern Amhara Regions. DVM Thesis submitted to Addis Ababa University Faculty of Veterinary Medicine in partial fulfillment of first Degree of Doctor of Veterinary Medicine, Debrezeit.
- Duraffour, S., Meyer, H., Andrei, G., Snoeck, R., 2011. Camelpox virus. *Antiviral Research* 92, 167–186.
- Gubser, C., Smith, G.L., 2002. The sequence of camelpox virus shows it is most closely related to variola virus, the cause of smallpox. *Journal of General Virology* 83, 855–872.
- Khalafalla, A.I., Ali, Y.H., 2007. Observations on risk factors associated with some camel viral diseases. *France, Montpellier*, 101–105.
- Khalafalla, A.I., Mohamed, M.E.H., 1996. Clinical and epizootiological features of camelpox in Eastern Sudan. *Journal of Camel Practice and Research* 3, 99–102.
- Khalafalla, A.I., Mohamed, M.E.M., 1998. Camel pox in the Sudan - Part 2. Some properties of camelpox viruses isolated in the Sudan. *Journal of Camel Practice and Research* 5, 235–238.
- Megerssa, B., 2010. An epidemiological study of major camel diseases in the Borana lowland, Southern Ethiopia. DCG Report No. 58.
- Meyer, H., Ropp, S.L., Esposito, J.J., 1997. Gene for A-type inclusion body protein is useful for a polymerase chain reaction assay to differentiate orthopoxviruses. *Journal of Virological Methods* 64, 217–221.
- Meyer, H., Rziha, H.J., 1993. Characterization of the Gene Encoding the A-Type Inclusion Protein of Camelpox Virus and Sequence Comparison with Other Orthopoxviruses. *Journal of General Virology* 74, 1679–1684.
- MOARD-PADS, 2004. Federal Democratic Republic of Ethiopia Ministry of Agriculture and Rural Development, Pastoral areas Development Study MOARD-PADS livestock resources study 8. livestock production and marketing TECHNIPLAN in association with MCE, Agristudio Addis Ababa and Rome.
- OIE, 2008. Camel pox. *OIE Terrestrial Manual*, 1177–1184.
- Sergeant, E.Z., 2012. Epitools epidemiological calculators. AusVet Animal Health Services and Australian Biosecurity Cooperative Research Centre for Emerging Infectious Disease. <<http://epitools.ausvet.com.au>>.
- Wernery, U., 2000. Production of an attenuated camelpox vaccine (Ducapox). *Journal of Camel Practice and Research* 7, 117–119.
- Wernery, U., Kaaden, O.R., 2002. Camel pox. In: Daniel, E. (Ed.), *Infectious diseases in camelids*, Second ed. Blackwell Science Berlin, Vienna.

- Wernery, U., Zachariah, R., 1999. Experimental camelpox infection in vaccinated and unvaccinated dromedaries. *Journal of Veterinary Medicine Series B-Infectious Diseases and Veterinary Public Health* 46, 131–135.
- Wernery, U., Kaaden, O.R., Ali, M., 1997. Orthopox virus infections in dromedary camels in United Arab Emirates (UAE) during winter season. *Journal of Camel Practice and Research* 4, 51–55.
- Wernery, U., Meyer, H., Pfeffer, M., 1997. Camel pox in the United Arab Emirates and its prevention. *Journal of Camel Practice and Research* 4, 135–139.
- Wernery, U., Kinne, J., Zachariah, R., 2000. Experimental camelpox infection in vaccinated and unvaccinated guanacos. *Journal of Camel Practice and Research* 7, 153–157.
- Yousif, A.A., Al-Naeem, A.A., 2012. Recovery and molecular characterization of live Camelpox virus from skin 12 months after onset of clinical signs reveals possible mechanism of virus persistence in herds. *Veterinary Microbiology* 159, 320–326.